

Journal of Veterinary and Animal Sciences ISSN (Print): 0971-0701, (Online): 2582-0605

https://doi.org/10.51966/jvas.2022.53.4.643-650

# B-mode and Doppler ultrasound features of mammary neoplasms and their comparison with normal mammary glands in dogs<sup>#</sup>

Aleena Thomas<sup>1</sup>, Sudheesh S. Nair<sup>2</sup>, Reji Varghese<sup>2</sup>, Anoop S.<sup>3</sup>, Soumya Ramankutty<sup>2</sup>,

## V. R. Ambily<sup>4</sup> and K.D. John Martin<sup>5</sup>

Department of Veterinary Surgery and Radiology, College of Veterinary and Animal Sciences, Mannuthy, Thrissur- 680 651, Kerala Veterinary and Animal Sciences University, Kerala, India.

Citation: Aleena, T., Sudheesh S. N., Reji, V., Anoop S., Soumya R., Ambily, V.R. and Martin, J.K.D. 2022. B-mode and Doppler ultrasound features of mammary neoplasms and their comparison with normal mammary glands in dogs. *J. Vet. Anim. Sci.* **53**(4): 643-650 DOI: https://doi.org/10.51966/jvas.2022.53.4.643-650

Received: 08.06.2022 Accepted: 01.10.2022 Published: 31.12.2022

## Abstract

Canine mammary neoplasms are naturally occurring non-homogenous group of tumours with many resemblances to human breast cancer. In female dogs mammary tumours are of great clinical relevance due to the high prevalence and mortality rate, which varies according to the histopathological classification and clinical stage. The aim of the study was to compare the ultrasonographic features of the normal mammary gland with benign and malignant mammary neoplasms in dogs, through assessed by B-mode and Doppler mode ultrasonography. Ultrasonographic examination of seven normal mammary glands along with six benign and 12 malignant mammary neoplasms were performed. Among the parameters evaluated by B-Mode ultrasonography, significant differences were found (p < 0.01) in the tumour margin and invasiveness of neoplasms, where malignant tumours were invasive with uncircumscribed margin. Significant difference was also found in the presence of posterior acoustic enhancement (p < 0.05) between benign and malignant mammary neoplasms. Elevated peak systolic velocity of blood flow within the tumour vessels in malignant mammary neoplasm was the only feature assessed with Doppler mode having significant difference.

**Keywords**: Canine mammary neoplasm, B-Mode ultrasonography, margin, invasiveness, posterior acoustic enhancement

#Part of MVSc thesis submitted to Kerala Veterinary and Animal Sciences University, Pookode, Wayanad, Kerala

- 1. MVSc Scholar
- 2. Assistant Professor
- 3. Professor
- 4. Assistant Professor, Department of Veterinary Clinical Medicine, Ethics and Jurisprudence
- 5. Professor and Head \*Corresponding author:aleenathomas377@gmail.com, Ph: 8289838054

Copyright: © 2022 Aleena *et al.* This is an open access article distributed under the terms of the Creative Commons Attribution 4.0 International License (http://creativecommons.org/licenses/by/4.0/), which permits unrestricted use, distribution, and reproduction in any medium, provided the original author and source are credited.

Mammary neoplasms are among the most prevalent tumour types in bitches, followed by cutaneous tumours, and accounts for nearly 50 percent of all the tumours reported in dogs (Mohammed et al., 2011). Female dogs have a higher incidence of mammary neoplasia compared to male dogs (Nair et al., 2021). Accurate diagnosis and prognosis are important in the prevention and reduction of morbidity and mortality associated with mammary tumours in dogs. Clinical signs, history, physical and cytological examination are commonly used to make a presumptive diagnosis of mammary tumours. However, histopathological evaluation is necessary to establish a definitive diagnosis. Though mammary mass biopsies provide a definitive diagnosis, they are typically excisional. A non-invasive technique that could give insights into the details of the parenchyma and invasiveness as an indicator of malignancy, will prove very useful for effective surgical management of mammary neoplasms. This distinction prior to surgical excision would allow for a reduction in the number of biopsies, especially in animals with multiple tumours (Nyman et al., 2005).

Benign mammary lesions are a diverse group of tissue alterations that include developmental abnormalities, fibrocystic inflammatory changes. lesions. stromal lesions, and neoplasms; only neoplastic lesions are implicated for an increased risk in the development of a subsequent mammary tumour. Malignant neoplasms are characterised by complete loss of architecture and extensive vascularisation (Sorenmoet al., 2003). Under such circumstances. unnecessary invasive procedures could be avoided through presurgical, non-invasive demarcation of neoplastic and non-neoplastic benign lesions. The present study was carried out to compare the various B-mode and Doppler ultrasound features of normal mammary glands with benign and malignant mammary neoplasms in dogs, to assess their predictiveness for malignancy.

#### Materials and methods

## Animals

A total of 25 female dogs including seven apparently healthy female dogs, 12

dogs with malignant mammary neoplasia, and six dogs with benign mammary neoplasia presented to the Veterinary Hospitals of Kerala Veterinary and Animal Sciences University at Mannuthy and Kokkalaiover a period of ten months from June 2021 to March 2022, formed the subject of the study.Detailed ultrasonographic evaluation of the mammary glands were carried out before the surgical intervention. All the animals with mammary tumour were subjected to surgical management and tumour excisional biopsy were subjected to histopathological evaluation which confirmed 12 cases as malignant mammary neoplasm and six as benign neoplasm.

#### Ultrasonographic study

The animals were restrained either in dorsal or lateral recumbency on an examination table after clipping the hair on and around the mammary gland. Ultrasonographic evaluation was conducted in all cases using ultrasound machine, Mylab X8 Exp®, Esaote, Geneva, equipped with a 4-15 MHz linear array transducer, after applying a liberal coating carboxymethylcellulose of ael. Different ultrasonographic features of mammary glands.such as echotexture (homogeneous or heterogeneous). contours (defined undefined), invasiveness (present or or absent), and other findings such as presence of cystic, anechoic, and hyperechoic areas were evaluated.

#### Statistical analysis

Data was statistically analysed with SPSS version 24.0, where parametric variables were tested using independent sample T test and one way ANOVA. Non-parametric variables were analysed with the Mann-Whitney U test.

#### **Results and discussion**

#### Echotexture

B-mode ultrasonographic evaluation of mammary glands in seven healthy female dogs revealed a characteristic architecture of the mammary gland with three distinct layers (Fig. 1A). The uppermost layer of medium echogenicity represented the skin

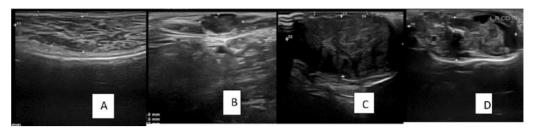

Fig. 1. Sonographic images of mammary gland depicting echotexture. (A) Normal healthy mammary gland. (B) Homogenous echotexture of a benign mammary neoplasm. (C) Heterogenous echotexture of a benign mammary neoplasm. (D) Heterogenous echotexture of a malignant mammary neoplasm

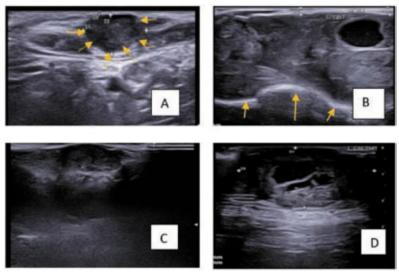

Fig. 2. (A) A benign mammary neoplasm with regular margin (arrows). (B) A malignant mammary neoplasm with undefined margins (arrows). (C) A benign mammary neoplasm without posterior acoustic enhancement. (D) A malignant mammary neoplasm with posterior acoustic enhancement (arrows).

over the gland. Mammary tissue was visible on the ultrasound image as a middle layer of heterogenous echotexture with intermittent hyper-echoic and hypo-echoic areas. The muscular layer was the most profound layer of medium echogenicity which was separated by a thin hyper-echoic layer of abdominal fascia. The findings were in accordance with Traschet *al.* (2007) and Balaciet *al.* (2015), who reported that mammary parenchyma had coarse-grained structure with medium echogenicity.

In the study, classification of echotexture of the mammary lesion into homogenous or heterogenous was performed as per the reports of Nyland and Mattoon (2015). Homogeneous echotexture was present only in two cases out of the 18 cases of mammary gland neoplasm, as depicted in table 1 (Fig. 1B). Out of the six benign cases, only two cases depicted homogeneous echotexture on B-mode ultrasonography, whereas for the remaining four cases of benign tumour and 12 malignant cases, the echotexture appeared to be heterogenous in nature and no statistical difference was found between benign and malignant canine mammary tumours with regard to echotexture (Fig. 1C and 1D). The findings of the present study were in agreement with Tagawa et al. (2016) and Vannozziet al. (2018) who observed no disparities in ultrasonographic findings of echotexture between benign and malignant mammary lesions. On the contrary, the results of the present study were not in agreement with Bastanet al. (2009), Soler et al. (2016), and Guedes et al. (2020) who reported heterogenous echotexture of mammary lesions with malignancy and homogenous echotexture for benign lesions.

## Contours/Margins

The margin or contours of mammary gland in all seven apparently healthy dogs studied were regular and defined (fig. 2B). The findingwas similar to Traschet al. (2007) and Balaciet al. (2015). The contours or margin of benign and malignant mammary lesions were either defined or undefined. For all the six cases of benign mammary neoplasm. a defined or distinct margin was evident on B-mode ultrasound imaging. However, all the 12 cases of malignant mammary neoplasms were found to have an undefined margin on B-mode ultrasonography (Fig. 2B). The defined and undefined margins were statistically analysed between the benign and malignant group of mammary neoplasms. There was a significant difference in margin between benign and malignant groups of mammary neoplasm (p<0.01). Similar findings were reported by Nyman et al. (2006b), Mohammed et al. (2011) and Sleeckxet al. (2011).

#### Posterior acoustic enhancement

Posterior acoustic enhancement was not evident in the ultrasonographic evaluation of mammary glands in any of the seven normal, apparently healthy dogs and six cases of benign mammary neoplasms. The presence of posterior acoustic enhancement was detected on ultrasound evaluation of six malignant mammary neoplasms, whereas the artifact was absent in the remaining six cases of malignant mammary neoplasm (Table 1). The presence of the artifact in malignant mammary neoplasms was statistically significant (p<0.05) when compared with the benign group of mammary gland neoplasm and hence it can be considered as a specific finding for malignant mammary neoplasms. The findings of the present study were not in accordance with the reports of Soler et al. (2016) who identified acoustic enhancement equally evident in both the groups of tumours. Stavros et al. (1995) documented the desmoplastic host response to the mammary neoplasia, attenuated sound beam, and thus resulted in acoustic shadowing which was seen behind the tumour and the enhancement could be attributed by necrosis. According to Nyman et al. (2006a) presence of posterior acoustic enhancement could be

associated with the prevalence of necrotic and cystic regions within the canine mammary neoplasms.

#### Invasiveness

The parameter invasiveness was not included for the ultrasonographic assessment of mammary gland in all the seven apparently healthy dogs as the normal mammary gland architecture depicted a distinct three-layered structure with defined and regular margins.

A statistically significant difference was observed for the invasive nature of neoplasm between benign and malignant mammary neoplasms (p< 0.01), with only one out of five benign mammary neoplasm exhibiting the feature, whereas 11 out of 18 cases of malignant mammary neoplasms displayed invasiveness to adjacent tissue. The findings were in agreement with Nyman *et al.* (2006b) who observed invasiveness more commonly with malignant tumours than benign tumours. Similarly, Sleeckx*et al.* (2011) reported invasive expansion of mammary lesion into surrounding tissue as a prevalent characteristic of malignant tumours.

#### Doppler ultrasonography

## Vascular visualisation by colour flow

The major colour Doppler ultrasound finding of normal mammary glands in seven apparently healthy female dogs was the absence of neovascularisation. Neovascularisation could be identified from the abnormally numerous vascular supply to the mammary gland which is evident in mammary neoplasms.

The presence or absence of vascular visualisation and the pattern of vascular flow for various mammary gland neoplasms studied are enlisted in Table 4.9. Using colour-flow Doppler, the presence of vascular flow was detected in 15 mammary gland lesions and it included four benign and 11 malignant neoplasms. Three cases of neoplasms showed no detectable vascularisation. With regard to the flow distribution in benign neoplasms, vascularisation was detected only in four lesions among the six benign neoplasms (Fig.

Parameters		Benign mammary tumour (n=6)	Malignant mammary tumour (n=12)	p value	
Echotexture	Homogenous	2	0	0.61	
	Heterogenous	4	12		
Contours/Margin	Defined	6	0	0.00**	
	Undefined	0	12		
Posterior acoustic	Present	0	6 0.000*		
attenuation	Absent	6	6	0.039*	
Invasiveness	Present	1	11	0.002**	
	Absent	5	1		

Table 1. B-mode ultrasound features of mammar	y neoplasms (n=18)
---	--------------------

\*Indicates significance at 5 per cent level of significance

\*\*Indicates significance at 1 per cent level of significance

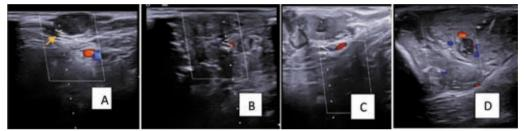

Fig. 3. (A) A benign mammary neoplasm with peripheral flow pattern (arrows). (B) A malignant mammary neoplasm with central flow pattern. (C) A malignant mammary neoplasm with peripheral flow. (D) A malignant mammary neoplasm with mixed pattern of neovascularisation.

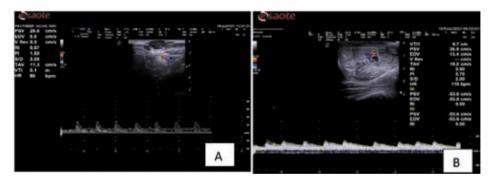

Fig.4. Spectral Doppler ultrasonographic image of mass with tumour neovascularisation and blood flow velocity waveforms in (A) A benign mammary neoplasm (B) A malignant mammary neoplasm

3). The peripheral pattern was detected in three cases and central pattern in a single case. Among malignant mammary neoplasms (n=12), vascularisation was detected in 11 cases, with most commonly observed flow pattern as central (n=6), followed by peripheral (n=3) and mixed patterns (n=1) (Table 2). The vascular flow pattern was classified into central, peripheral and mixed, based on the distribution of vascular flow. This finding was in accordance with the reports of Feliciano*et al.* (2017), who noticed higher proportion of vascularisation in

malignant tumours. Similar findings were also given by Nyman *et al.* (2005) who opined that an abnormal vascular supply was induced by malignant tumours and as the result of strong angiogenesis greater number of small vessels were present throughout the tumour.

## Peak Systolic Velocity (PSV)

Vascular indices were measured to quantify the blood flow within the tumour vessels and hence the various vascular indices

Deveryeteve		Tumour classification		
Parameters		Benign (n=12)	Malignant (n=6)	
Presence of vascular flow	Present	4	11	
Presence of vascular now	Absent	2	1	
	Central	1	6	
Flow distribution	Peripheral	3	3	
(Vascular pattern)	Mixed	nil	2	

Table 2. Parameters evaluated by Colour Doppler ultrasonography

**Table 3.** Ultrasonographic parameters evaluated by Spectral Doppler for the different groups of tumours

Parameter	Benign tumour Mean ± SE	Malignant tumour Mean ± SE	p value
Peak Systolic velocity(cm/s)	26.19±1.44	41.16±5.54	0.02*
End Diastolic velocity(cm/s)	7.30±0.55	9.40±1.54	0.21
Resistivity index	0.72±0.01	0.74±0.03	0.60

\*Indicates significance at 5 per cent level of significance

were included only for the assessment of clinical cases of mammary neoplasm and not for apparently healthy normal dogs. The mean peak systolic velocity (PSV) obtained for benign and malignant mammary neoplasms are enlisted in Table 3. The mean PSV for benign mammary neoplasm was 26.19±1.44 cm/s, and was found to be lower than that of malignant neoplasm (41.16±5.54 cm/s). There was significant difference in PSV of benign and malignant mammary neoplasms (p<0.05). The findings were in accordance with Dock et al. (1991) who opined that the absence of nonstriated musculature, characteristic tapering seen in normal vessels and presence of similar structural organisation of large capillaries or sinusoids resulted in obstruction, arteriovenous shunts, abnormal course and distribution of tumour vessels which in turn altered the blood flow velocity and manifested as accelerated flow on Doppler sonography.

End Diastolic Velocity (EDV)

The mean end diastolic velocity (EDV) obtained for benign and malignant mammary tumours are enlisted in Table 3. For malignant group of mammary tumours, the mean EDV was  $9.40\pm1.54$  cm/s. The mean value for benign lesions was  $7.30\pm0.55$  cm/s. Statistically no significant difference was detected for EDV

between benign and malignant group of mammary neoplasms. The findings of the present study were in agreement with Soler *et al.* (2016) and Mulazimoglu*et al.* (2016) who found Doppler ultrasonography techniques, insufficient to distinguish malignancy in canine mammary tumours.

## Resistivity Index (RI)

The mean RI obtained for benign and malignant canine mammary lesions were  $0.72\pm0.01$  and  $0.74\pm0.03$  respectively (Table 3). There was no significant difference for the value between benign and malignant mammary lesions. This was in accordance with the findings of Soler *et al.* (2016) and Mulazimoglu*et al.* (2016).

## Conclusion

In conclusion, the contours or margin of mammary neoplasm, nature of tumour invasiveness, posterior acoustic enhancement and peak systolic velocity of the tumour vessels were the most consistent ultrasonographic featureswhich showed statistically significant difference between the two group of mammary neoplasm. In order to reach a definitive diagnosis, detailed histological study is required.

648

**Conflict of interest:**The authors declare that they have no conflict of interest.

## References

- Balaci, I.M., Ciupe, S., Pop, A.R., Parlapan, L., Arion, A., Vasiu, I., Purdoiu, R., Papuc, I. and Groza, I.S. 2015. Ultrasonographic findings of mastitic and normal mammary gland in bitches. *Bull. Univ. Agric. Sci. Vet. Med. Cluj. Napoca.***72**: 110-116.
- Bastan, A., Ozenc, E., Pir, Y.I. and Baki, A.D. 2009. Ultrasonographic evaluation of mammary tumors in bitches. *Kafkas Univ. Vet. Fak.Derg.* **1**: 81-86.
- Christy, M.J., Sajitha, I.S., Devi, S. S., Dhanush, K. B. and Sudheesh, S. N. 2022. Study on histopathological subtypes and grading of canine mammary tumours. *J. Vet. Anim.Sci.* **53**: 85-88.
- Dock, W., Grabenwoger, F., Metz, V., Eibenberger, K. and Farres, M.T. 1991. Tumor vascularizationassessment with duplex sonography. *Radiology*, **181**: 241-244.
- Feliciano M.A.R., Uscategui R.A.R., Maronezi M.C., Simões A.P.R., Silva P., Gasser, B. and Vicente, W.R.R. 2017. Ultrasonography methods for predicting malignancy in canine mammary tumors. *PLoS One.* **22**: 1-14.
- Guedes, P.E.B., Daniel, H.B.T., Sampaio, K.M.O.R., da Silva, E.B., Ferreira, M.L., de Lavor, M.S.L., de Oliveira Clark, R.M., Wenceslau, A.A., Abou Said, R. and Silva, F.L. 2020. Clinical and Ultrasonographic Aspects of Benign and Malignant Mammary Tumors in Female Dogs. *Acta Sci. Vet.* 48: 1723-1731.
- Mohammed, S.I., Meloni, G.B., Parpaglia, M.P., Marras, V., Burrai, G.P., Meloni, F., Pirino, S. and Antuofermo, E. 2011. Mammography and ultrasound imaging of preinvasive and invasive canine spontaneous mammary cancer and their similarities to human breast cancer. *Cancer Prev. Res.* **4**: 1790-1798.

- Mulazimoglu, S.B., Beceriklisoy, H.B., Schafer-Somi, S., Kaya, M., Bumin, A., Ozenc, E., Gultiken, N., Kanca, H., Gunen, M.Z., Kutsal, O. and Emre, B. 2016.
  B-mode echotexture analysis and color doppler sonography in canine mammary tumors. *Kafkas Univ. Vet. Fak. Derg.* 22: 961-969.
- Nair, S.S., Krishna, B.D., Usha, N.P. and Martin, K.J. 2021. Occurrence of canine mammary and skin/subcutaneous neoplasms in and around thrissur district of Kerala during 2017-2020: a review of 265 cases. *J. Vet. Anim. Sci*, **52**: 350-356.
- Nyland, T.G. and Matton, J.S. 2015. *Small Animal Diagnostic Ultrasound*. (3<sup>rd</sup> Ed.). Elsevier-Saunders, Missouri, pp. 1– 49.
- Nyman, H.T., Kristensen, A.T., Skovgaard, I.B.M., McEvoy, F.J. 2005. Characterization of normal and abnormal canine superficial lymph nodes using gray-scale B-mode, color flow mapping, power and spectral Doppler ultrasonography: a multivariate study. *Vet. Radiol. Ultrasound*, **46**: 404– 410.
- Nyman, H.T., Kristensen, A.T., Lee, M.H., Martinussen, T. and Mcevoy, F.J. 2006a. Characterization of canine superficial tumors using gray-scale B mode, color flow mapping, and spectral doppler ultrasonography-a multivariate study. *Vet. Radiol. Ultrasound*, **47**: 192-198.
- Nyman, H.T., Nielsen, O.L., Mcevoy, F.J., Lee, M.H., Martinussen, T., Hellmen, E. and Kristensen, A.T. 2006b. Comparison of B-mode and Doppler ultrasonographic findings with histologic features of benign and malignant mammary tumors in dogs. *Am. J. Vet. Res.* **67**:985-991.
- Sleeckx, N., De Rooster, H., Veldhuis Kroeze, E.J.B., Van Ginneken, C. and Van Brantegem, L. 2011. Canine mammary tumours, an overview. *Reprod. Dom. Anim.* **46**: 1112-1131.
- Soler, M., Dominguez, E., Lucas, X., Novellas,

R., Gomes-Coelho, K.V., Espada, Y. andAgut, A. 2016. Comparison between ultrasonographic findings of benign and malignant canine mammary gland tumours using B-mode, colour Doppler, power Doppler and spectral Doppler. *Res. Vet. Sci.* **107**: 141-146.

- Sorenmo, K. 2003. Canine mammary gland tumors. *Vet. Clin. Small Anim. Pract.* **33**: 573-596.
- Stavros, A.T., David, T., Cynthia, L.R., Mark, A.D., Steve, H.P. and Gale, A.S. 1995. Solid breast nodules: use of sonography to distinguish between benign and malignant lesions. *Radiology*, **196**: 123-134.

- Tagawa, M., Kanai, E., Shimbo, G., Kano, M. and Kayanuma, H. 2016. Ultrasonographic evaluation of depth–width ratio (D/W) of benign and malignant mammary tumors in dogs. *J. Vet. Med. Sci.* **78**: 521-524.
- Trasch, K., Wehrend, A. and Bostedt, H. 2007. Ultrasonographic description of canine mastitis. *Vet. Radiol. Ultrasound*, **48**: 580-584.
- Vannozzi, I., Tesi, M., Zangheri, M., Innocenti, V.M., Rota, A., Citi, S. and Poli, A. 2018. B-mode ultrasound examination of canine mammary gland neoplastic lesions of small size (diameter < 2 cm). Vet. Res. Commun. 42: 137-143.